Photo Clinic

## **Ball in Chest**

Mohammad Bagher Rahim, MD, Mohammad Hossein Mandegar, MD, Farideh Roshanali, MD\*

Shariati General Hospital, Tehran University of Medical Sciences, Tehran, Iran.

A 50-year-old male underwent a check-up for an insurance company. Chest X-ray revealed a large ball-like lesion in the posterior mediastinum. The finding was confirmed by computed tomography (CT) scan (Figure 1). The patient was referred to our center, where he had a successful mass removal surgery (Figure 2). Pathology identified the mass as neurinoma.

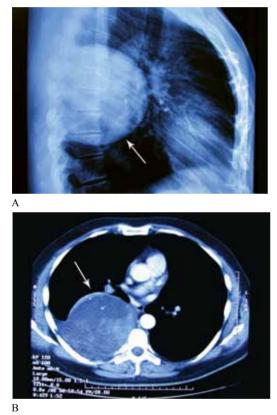

Figure 1. Chest X-ray (A) and computed tomography (CT) scan (B), revealing a large ball-like lesion in the chest (arrows)

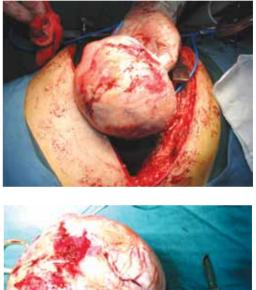

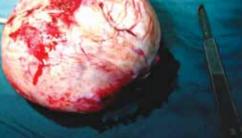

Figure 2. The removed mass

J Teh Univ Heart Ctr 2012;7(4):192

This paper should be cited as: Rahim MB, Mandegar MH, Roshanali F. Ball in Chest. J Teh Univ Heart Ctr 2012;7(4):192.

Keywords: Mass chest X-Ray • Thorax • Neoplasms

\*Corresponding Author: Farideh Roshanali, Shriati Hospital, North Kargar Street, Tehran, Iran. Tel: +98 912 3093151. Fax: +98 21 88797353. E-mail: farideh\_roshanali@yahoo.com.