Photo Clinic

Loss of Guide Wire: A Rare Complication of Intra-Aortic Balloon Pump Insertion

Manouchehr Hekmat, MD¹, Hamid Ghaderi, MD¹, Seyedeh Adeleh Mirjafari, MD^{2*}

¹Shahid Modarres Hospital, Shahid Beheshti University of Medical Sciences, Tehran, Iran. ²Brain and Spinal Injury Research Center (BASIR), Tehran University of Medical Sciences, Tehran, Iran.

At the final stages of a coronary artery bypass graft operation on a 64-year-old man, an experienced physician attempted to insert an intra-aortic balloon pump into the femoral artery via the Seldinger technique. However, while the balloon pump was being passed over the guide wire, the latter was completely lost.

The guide wire should be held at the tip at all times to prevent passage into the vessel. Strict adherence to this rule will prevent guide-wire loss, which is, albeit rare and completely avoidable, a potentially life-threatening complication of central vein or artery catheterization, with reported fatality rates of up to 20% when the whole wire is lost. The literature contains several reports on guide-wire loss during central venous, arterial, and hemodialysis catheterization, but we report for the first time the loss of a guide wire as a rare complication of intra-aortic balloon pump insertion.

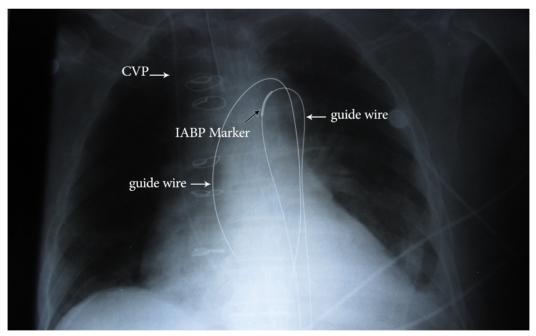

Figure 1. Chest X-ray, showing the lost guide wire IABP, Intra-aortic balloon pump

J Teh Univ Heart Ctr 2015;10(1):68.

Keywords: Coronary artery bypass • Catheterization • Medical errors

*Corresponding Author: Seyedeh Adeleh Mirjafari, Brain and Spinal Injury Research Center (BASIR), Imam Khomeini Hospital Complex, End of Keshavarz Boulevard, Tehran, Iran. 1419733141. Tel: +98 21 66581561. Fax: +98 21 66938885. E-mail: adeleh_60@yahoo.com.

68