Case Report

Transcatheter Closure of Partially Ligated Vertical Vein after Surgical Correction of Supracardiac Total Anomalous Pulmonary Venous Connection

Hamid Amoozgar, MD^{1*}, Maryam Ahmadipoor, MD¹, Ahmad Ali Amirghofran, MD²

Received 29 May 2013; Accepted 12 January 2014

Abstract

Total anomalous pulmonary venous connection (TAPVC) is an anomaly in which the pulmonary veins are directly connected to one of the systemic veins or drain into the right atrium. Management of pulmonary hypertension after the total correction of this congenital cardiac anomaly is very important. Unligation of the vertical vein in the supracardiac type of this anomaly can be a draining pathway for the prevention of postoperative pulmonary hypertension crisis. Late onset transcatheter closure of the unligated vertical vein after a decrease in pulmonary pressure with the Amplatzer vascular plug type Ican prevent residual left-to-right shunting. Here we describe two patients who previously underwent surgical correction of supracardiac TAPVC and their vertical veinwas partially ligated due to severe pulmonary hypertension. Consequently, because of increased left-to-right shunting in the follow-up period, transcatheter occlusion of the vertical vein was done for them and this procedure seemed safe and less invasive compared to the surgical approach. At 2 years follow-up, there was marked pulmonary artery pressure and clinical improvement.

J Teh Univ Heart Ctr 2015;10(3):152-155

This paper should be cited as: Amoozgar H, Ahmadipoor M, Amirghofran AA. Transcatheter Closure of Partially Ligated Vertical Vein after Surgical Correction of Supracardiac Total Anomalous Pulmonary Venous Connection. J Teh Univ Heart Ctr 2015;10(3):152-155.

Keywords: Cardiac catheterization • Pulmonary veins • Septal occluder device

Introduction

Total anomalous pulmonary venous connection (TAPVC) is defined as an anomaly in which the pulmonary veins have no connection with the left atrium. Rather, the pulmonary veins are directly connected to one of the systemic veins or drain into the right atrium.

The frequency of TAPVC is between 1-1.5% of all congenital heart diseases and it can be associated with other cardiac anomalies, especially the heterotaxysyndrome.² The signs and symptoms of TAPVC are variable depending

on the site of the drainage of the pulmonary veins and the presence of an obstructive lesion in the pulmonaryvenous channel.³ Patients with unobstructed TAPVC are usually asymptomatic at birth; however, by the first few weeks of life, they will present with evidence of a large left-to-right shunt, cardiomegaly, failure to thrive,mild cyanosis, and cardiorespiratory failure. Children with obstructed TAPVC will present with respiratory problems, hypoxia, pulmonary hypertension, rapid progression to cardiorespiratory failure, andrespiratory-distress-syndrome-like pattern.^{1, 2} These children require urgent repair, while those with unobstructed

¹Neonatology and Cardiac Research Center, Shiraz University of Medical Sciences, Shiraz, Iran.

²Cardiac Surgery Department, Shiraz University of Medical Sciences, Shiraz, Iran.

^{*}Corresponding Author: Hamid Amoozgar, Professor of Pediatric Cardiology, Pediatric Department, Division of Pediatric Cardiology, Namzi Hospital, Zand Street, Shiraz, Iran. 7193711351. Tel:+987136474298. Fax: +987136474298. E-mail:amozgah@sums.ac.ir.

TAPVC can have a more elective correction.²

The surgical repair of supracardiac TAPVC has undergone several modifications, and most surgeons prefer to ligate the vertical vein to prevent residual left-to-right shunting. However, with smaller left-sided chambers and noncompliant left atrium, an unligated vertical vein may improve survival by providing a transitory decompression of the right side of the heart for postoperative pulmonary hypertension crises.³ The unligated vertical vein has been reported to atrophy spontaneously, but there have been reports where the unligated vertical vein remains patent and results in significant symptoms due to a left-to-right shunt.⁴ Such patients can be candidates for percutaneous angiographic closure by device. The transcatheter closure of the unligated vertical vein with a ductus occluder in supracardiac TAPVC has been reported in a few instances.^{5,6}

In this study, we report the transcatheter closure of a partially ligated vertical vein using the vascular plug device in our patients with previous repair of supracardiac TAPVC.

Case Report

Patient 1

A 2-year-old (10 kg) infant with unobstructed supracardiac TAPVC underwent surgical correction at Faghihi Hospital, Shiraz, Iran. Preoperative echocardiography showed that the pulmonary venous channel drained through a vertical vein into the innominate vein and thereafterinto the superior vena cava. During surgery, the vertical vein was partially banded due tohigh pulmonary artery pressure. After discharge, the patient presented with a gradual decrease in pulmonary pressure and desirable weight gain. In echocardiography, return of the pulmonary veins to the left atrium, an open vertical vein with an ascending flow into the innominate vein, and mildly dilated right atrium and right ventricle were detected. Thus, the patient wascandidated for the percutaneous closure of the vertical vein by device.

Cardiac catheterization was performed 23months after the surgical correction. Through a 5-Fr sheath via the femoral vein, a 5-Fr NIH catheter was advanced to the branch pulmonary arteries. Injection of contrast showed that the pulmonary veins drainedinto the left atrium and flowedinto the innominate vein through a patent and dilated vertical vein. In addition, a 5-Fr right Judkins catheter was advanced over a 0.035-in guide wire through the superior vena cava and theinnominate vein into the vertical vein. The mean pressure in the vertical vein was 10mmHg, mean right atrial pressure was 6 mmHg, right ventricular pressure was 40 mmHg, and mean pulmonary artery pressure was 17 mmHg.

Angiography of the vertical vein demonstrated that it drained into the innominate vein (Figure 1). In the anteroposterior view, the diameter of the stenotic part of the

vertical vein was 7 mm. Subsequently, the ascending vein was occluded with a 10-mm vascular plug type I (Figure 2). Post-occlusion angiography in the ascending vertical vein showed a minimal residual flow (Figure 3). During a 2-year follow-up period, the infant showed no increase inpulmonary artery pressure.

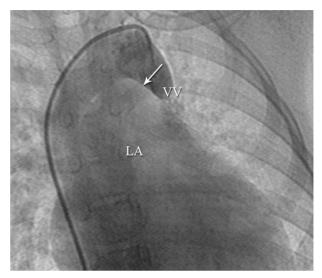

Figure 1. Angiographic imaging of Case # 1 in the anteroposterior projection, revealing the passage of the contrast dye (arrow) from the innominate vein through a patent vertical veininto the left atrium.

LA, Left atrium; Inno, Innominate vein; RA, Right atrium; SVC, Superior vena cava; VV, Vertical vein; LA, Left atrium

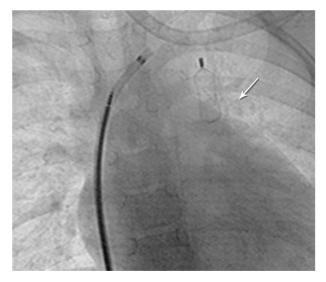

Figure 2. Angiogram in the anteroposterior view in Case #1 after the occlusion of the vertical vein with an Amplatzer vascular plug. The arrow shows vascular plug type 1.

Inno, Innominate vein; RA, Right atrium; SVC, Superior vena cava; VV, Vertical vein; LA, Left atrium

The Journal of Tehran University Heart Center 153

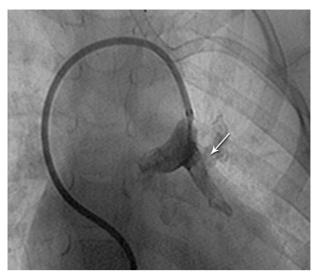

Figure 3. Angiogramin the anteroposterior view of Case # 2, demonstrating a catheter injection in the proximal portion of the vertical vein (arrow).

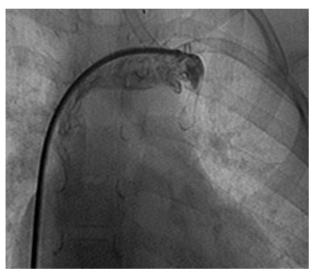

Figure 4. Angiogram in the anteroposterior view in Case # 2 after the device closure of the unligated vertical vein, demonstrating no flow through the vein

Inno, Innominate vein; RA, Right atrium; SVC, Superior vena cava; VV, Vertical vein; LA, Left atrium

Patient 2

A 5-year-old (15 kg) infant with unobstructed supracardiac TAPVC underwent surgical repair and the vertical vein was partially ligated as was described in the previous case.

Postoperative findings via echocardiography showed a gradual decrease in pulmonary pressure and good growth. In cardiac catheterization, which was performed 14 months after the primary repair, the mean right atrial pressure was 8 mmHg, right ventricular pressure was 30 mmHg, and mean pulmonary artery pressure was 21 mmHg. The stenotic part was 6 mm, and the vertical vein was successfully closed with an 8-mm vascular plug type 1 (Figure 4). The patient had a suitable condition during a 2-year follow-up period.

Discussion

TAPVC is categorized into four types defined by the site ofthe entry of the anomalous connection. The most common type is the supracardiac type, followed by the infracardiac type, while the cardiac and mixed types are relatively uncommon. Nowadays, the mortality rate has decreased due to the recent modifications in the surgical repair; i.e., leaving the vertical vein open at the time of TAPVC correction inpatients with a significantly small and non-compliant left atrium. 4, 7, 8

Maully J. Shah et al.⁵ suggested that leaving the vertical vein patent at the time of TAPVC repair may afford better postoperative conditions by providing a temporary popoff for pulmonary hypertensive crisis.⁵ Since the patient's venous pathway can continue to function as a conduit for a significant left-to-right shunt, this overload increases the work of the right heart chambers and leads to symptoms. Consequently, the transcatheter closure of an open vertical vein has been recommended. Few instances havealso been reported for the device closure of the vertical vein. N. Wilson⁶ and HG. Schneider et al.⁹ reported the successful closure of unligated vertical veins using ductus occluders in 2 patients with supracardiac TAPVC. Also, D. Kobayashi et al.4 reported the successful transcatheter closure of a persistent patent vertical vein usingthe Amplatzer vascular plug device and a Gianturco coil.

In the present study, we described 2 patients with partially ligated vertical veins who showed a gradual decrease in pulmonary pressure and improvement of cardiacas well as pulmonary function. The transcatheter closure of the open vertical veins with vascular plugs type I was done successfully and no adverse event was observed during a 2-year follow-up period. Therefore, this procedure could be a useful method for the closure of a persistent patent vertical vein in surgically corrected TAPVC.

Conclusion

The transcatheter closure of a partially ligated vertical vein using the vascular plug device in patients with previous repair of supracardiac TAPVC could be a useful and safe management modality for the prevention of subsequent complications due to residual left-to-right shunting.

Acknowledgements

We hereby thank the Research Improvement Center of Shiraz University of Medical Sciences, Shiraz, Iran and Ms. A. Keivanshekouh for improving the use of English in the manuscript.



References

- David W. Brown, Tal Geva. Anomalies of the pulmonary veins. In: Allen HD, Drisol DJ, Shaddy RE, Feltes TF, eds. Moss and Adams' Heart Disease in Infants, Children and Adolescent. 7th ed. Philadelphia: Lippincott Williams & Wilkins;2008. p. 782-784.
- Kanter KR. Surgical repair of total anomalous pulmonary venous connection. Semin Thorac Cardiovasc Surg Pediatr Card Surg Annu 2006:40-44.
- Chowdhury UK, Subramaniam KG, Joshi K, Varshney S, Kumar G, Singh R, Venugopal P. Rechanneling of total anomalous pulmonary venous connection with or without vertical vein ligation: results and guidelines for candidate selection. J Thorac Cardiovasc Surg 2007;133:1286-1294.
- Kobayashi D, Forbes TJ, Delius RE, Aggarwal S. Amplatzer vascular plug for transcatheter closure of persistent unligated vertical vein after repair of infracardiac total anomalous pulmonary venous connection. Catheter Cardiovasc Interv 2012;80:192-198.
- Shah MJ, Shah S, Shankargowda S, Krishnan U, Cherian KM. L-->R shunt: a serious consequence of TAPVC repair without ligation of vertical vein. Ann Thorac Surg 2000;70:971-973.
- Narula N, Wilson N, Kumar RS. Transcatheter closure of persistent unligated vertical vein after TAPVC surgery using the Amplatzer PDA device. Catheter Cardiovasc Interv 2007;70:117-119.
- Cope JT, Banks D, McDaniel NL, Shockey KS, Nolan SP, Kron IL. Is vertical vein ligation necessary in repair of total anomalous pulmonary venous connection? Ann Thorac Surg 1997;64:23-28.
- Cheung YF, Lun KS, Chau AK, Chiu CS. Fate of the unligated vertical vein after repair of supracardiac anomalous pulmonary venous connection. J Paediatr Child Health 2005;41:361-364.
- Hausdorf G, Schneider M, Hebe J, Morf G, Alexi V, Berdjis F, Weng YG, Hetzer R, Lange PE.Combined surgical-interventional procedure in congenital heart defects with postoperative, left ventricular dysfunction. Z Kardiol 1992;81:276-282.

The Journal of Tehran University Heart Center 155